A Transjugular Intrahepatic PortoSystemic Shunt (TIPPS)

TIPPS on CT scanogram



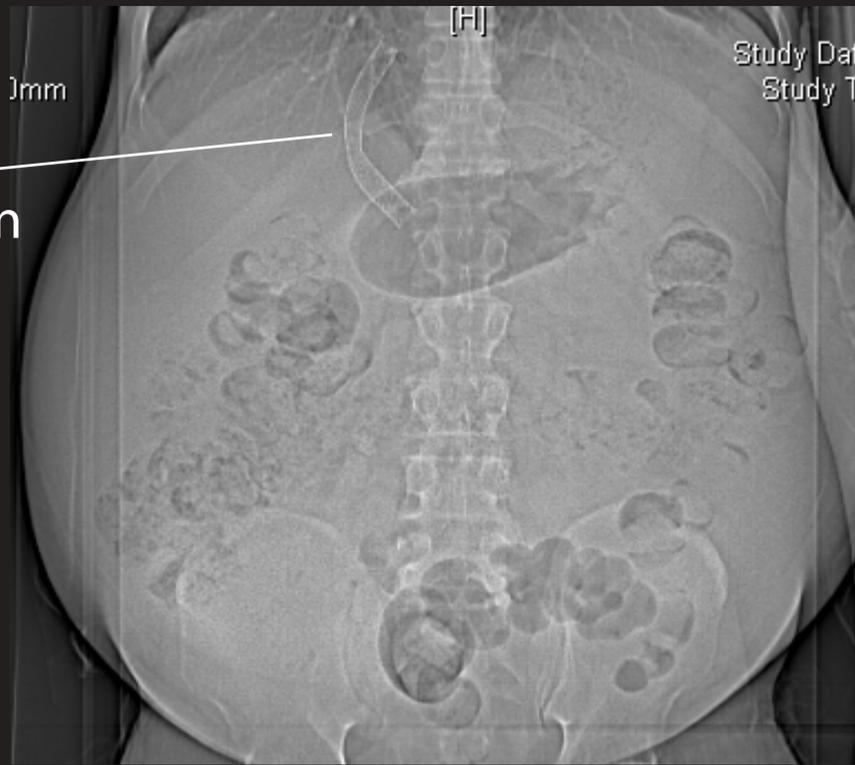

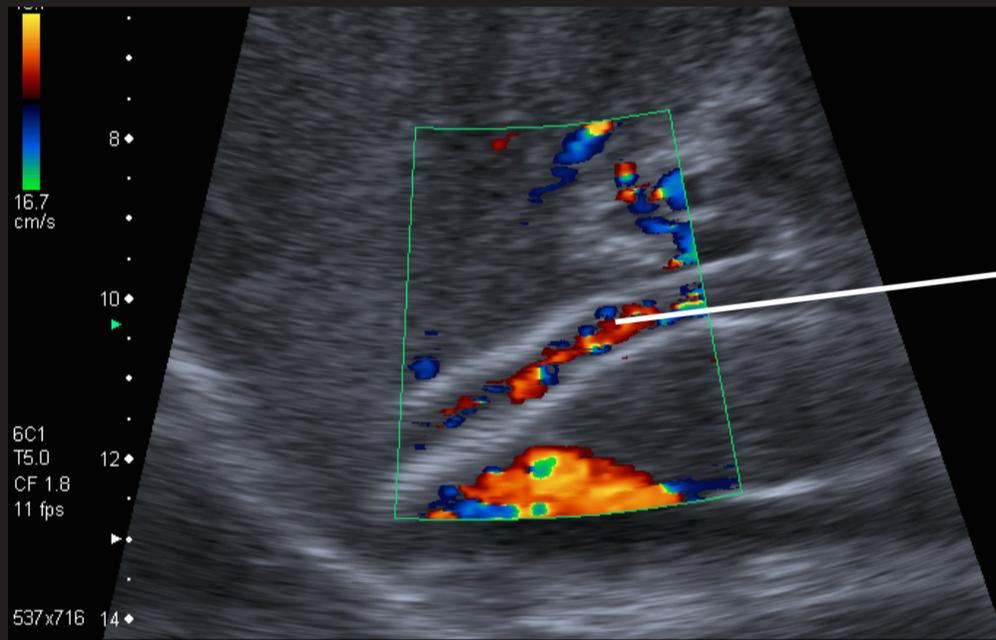

Duplex scan of liver showing flow within shunt

Surgical specimen at transplant showing TIPPS opened up between left branch of portal vein and right hepatic vein

